Acute bacterial infection

Impetigo contagiosa

erosion covered by honey colored crust

Impetigo contagiosa

polus imptego

large flaccid bullies Caused by staph. Aur

---

ecthyma

ecthyma

Superficial folliculitis

Multiple follicular papules and pustules on hair follicle

Boil

Superficial folliculitis

Infantile acne

Multiple follicular papules and pustules on hair follicle

Comedons (acne)

Acne conglobata

Typical inflammatory

Early

Rosacea

Skin manifestation in systemic diseases

Acanthosis necricans

Erythema nodosum

Inflammation of S.C fat

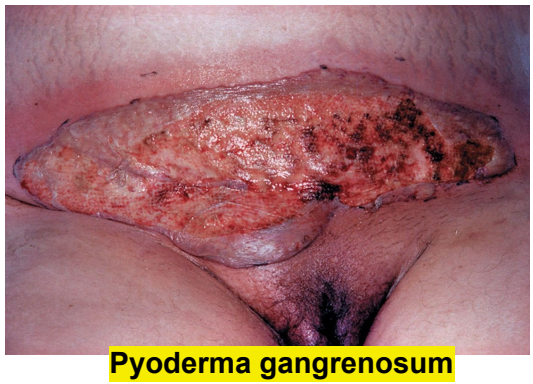

Pyoderma gangrenosum

Eruptive xanthoma

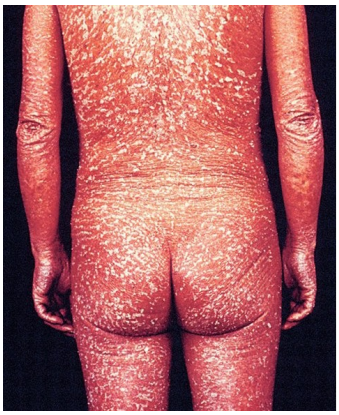

Erythroderma (exfoliative dermatitis)

Xanthelasma

Necrobiosis lipoidica

Associated with DM

Diabetic bullae

Diabetic foot

Finger clubbing

Necrobiosis lipoidica

للاطلاع